

Breastfeeding and Breast Cancer: Managing Lactation in Survivors and Women with a New Diagnosis

Helen M. Johnson & Katrina B. Mitchell

Annals of Surgical Oncology

ISSN 1068-9265

Volume 26

Number 10

Ann Surg Oncol (2019) 26:3032-3039

DOI 10.1245/s10434-019-07596-1

OCTOBER 2019 | VOL. 26 NO. 10

The Official Journal of
SOCIETY OF
SURGICAL ONCOLOGY®
AMERICAN SOCIETY OF
BREAST SURGEONS



ANNALS OF SURGICAL ONCOLOGY

AN ONCOLOGY JOURNAL FOR SURGEONS

Papers from the American Society of Breast Surgeons 20th Annual Meeting

**Dallas, TX
April 30–May 5, 2019**

**Guest Editors: Henry M. Kuerer, MD, PhD,
Dennis R. Holmes, MD**

 Springer

ISSN 1068-9265

FEATURED ARTICLES

Consensus Guidelines on Genetic Testing for Hereditary Breast Cancer from the American Society of Breast Surgeons
Eric R. Manahan, Henry M. Kuerer, Molly Sebastian...Walton A. Taylor

Patient Selection for Clinical Trials Eliminating Surgery for HER2-Positive Breast Cancer Treated with Neoadjuvant Systemic Therapy
Susie Sun, Raquel F. D. van la Parra, Gaiane M. Rauch...Henry M. Kuerer

Assessing Burnout and Professional Fulfillment in Breast Surgery: Results From a National Survey of the American Society of Breast Surgeons
Jennifer Q. Zhang, Luis Riba, Leo Magrini...Ted A. James

A Randomized Prospective Trial of Supine MRI-Guided Versus Wire-Localized Lumpectomy for Breast Cancer
Richard J. Barth Jr, Venkataramanan Krishnaswamy, Keith D. Paulsen...Tor D. Tosteson

The 2018 Compensation Survey of the American Society of Breast Surgeons
Brigid K. Killelea, Alicia S. Modestino, Jennifer Gass...Eric R. Manahan

The "Nipple Whipple"? A Pilot Study to Assess the Ergonomic Effects of Nipple-Sparing Mastectomy
Katherine Kopkash, Kevin Novak, Kristine Kuchta...Katharine Yao

A Comparison of Patient-Reported Outcomes After Breast-Conserving Surgery and Mastectomy with Implant Breast Reconstruction

Meghan R. Flanagan, Emily C. Zabor, Anya Romanoff...Mary L. Gemignani

 Springer

Your article is protected by copyright and all rights are held exclusively by Society of Surgical Oncology. This e-offprint is for personal use only and shall not be self-archived in electronic repositories. If you wish to self-archive your article, please use the accepted manuscript version for posting on your own website. You may further deposit the accepted manuscript version in any repository, provided it is only made publicly available 12 months after official publication or later and provided acknowledgement is given to the original source of publication and a link is inserted to the published article on Springer's website. The link must be accompanied by the following text: "The final publication is available at link.springer.com".



Breastfeeding and Breast Cancer: Managing Lactation in Survivors and Women with a New Diagnosis

Helen M. Johnson, MD¹, and Katrina B. Mitchell, MD²

¹Department of Surgery, Brody School of Medicine, East Carolina University, Greenville, NC; ²Breast Surgical Oncology, Presbyterian Healthcare Services – MD Anderson Cancer Network, Albuquerque, NM

ABSTRACT

Background. Supporting breastfeeding is a global health priority, yet few clinical guidelines exist to guide surgical oncologists in managing lactation during or after breast cancer treatment.

Methods. The literature was reviewed to identify evidence-based strategies for managing lactation during multidisciplinary breast cancer treatment or among breast cancer survivors.

Results. The majority of the evidence is from observational studies, with some higher levels of evidence, including systematic reviews and meta-analyses. Several significant gaps in knowledge remain.

Conclusions. This review serves as a comprehensive resource of evidence-based recommendations for managing lactation in breast cancer survivors and breastfeeding women with a new breast cancer diagnosis.

The relationship between breastfeeding and breast cancer is multifaceted. While a longer duration of breastfeeding is associated with multiple health benefits and a decreased lifetime risk of breast cancer, postpartum women are at risk for particularly aggressive breast cancers.^{1–3} A growing body of evidence supports several hypotheses regarding the biologic mechanisms underlying these observations.⁴ However, a paucity of literature exists to guide clinical management of lactation during or after breast cancer treatment. As national and global health

initiatives improve breastfeeding rates, surgeons increasingly will be faced with managing the intersection of lactation and breast cancer treatment.^{5,6}

This review will delineate evidence-based recommendations for managing lactation in breast cancer survivors and breastfeeding women with a new breast cancer diagnosis. Nearly all of the available evidence comes from observational studies (Table 1), and there are multiple gaps in knowledge. Recommendations should be utilized in the context of shared decision-making with the patient, including discussion of the limitations of the available data.

SUPPORTING LACTATION IN BREAST CANCER SURVIVORS

Due to the anatomic and physiologic impacts of their cancer treatment on lactation, breast cancer survivors who wish to breastfeed may face challenges. Support is essential, because the inability to produce sufficient breastmilk has been shown to be independently associated with significant long-term psychological stress among women diagnosed with breast cancer and other cancers during pregnancy.⁷ Survivors may benefit from an antepartum visit with an International Board Certified Lactation Consultant (IBCLC) and/or breastfeeding medicine physician, as well as close postpartum support.^{8,9} These women may derive significant psychosocial value from tailored peer-to-peer support groups; if none exist, they may find some overlap between their unique challenges and those of women who are breastfeeding after breast reduction surgery.¹⁰

Although multiple survey studies report that many breast cancer survivors fear that breastfeeding increases the risk of recurrence or a new primary breast cancer, no evidence exists to support this concern.^{11–14}

TABLE 1 Major sources, with levels of evidence, for key recommendations for lactation management strategies during multidisciplinary breast cancer care

	Recommendation	Source	Level of evidence
General considerations	Breastfeeding is protective against breast cancer, independent of the effect of parity on cancer risk	Collaborative Group on Hormonal Factors in Breast Cancer ²	Meta-analysis
Imaging	Ultrasound should be the first-line imaging modality for lactating women with a breast mass	diFlorio-Alexander et al. ³⁴	Expert consensus guidelines
	Lactation-related changes on breast magnetic resonance imaging do not preclude detection of breast lesions	Espinosa et al. ³⁹ Oh et al. ⁴⁰	Retrospective descriptive studies
Breast conservation therapy (BCT): lumpectomy and radiation	BCT impairs future lactational ability in most women, via both anatomic and histopathologic effects	Leal et al. ¹⁷	Systematic review
Chemotherapy	Breastfeeding is contraindicated during chemotherapy, with rare exceptions	Pistilli et al. ⁴⁴	Narrative review
	It may be possible to safely breastfeed between cycles in some cases	Anderson ⁴⁹	Expert opinion
	Breastfeeding success may be diminished in women who receive chemotherapy during pregnancy	Stopenski et al. ²⁴	Prospective cohort study
Endocrine therapy	Aromatase inhibitors are contraindicated in lactation	The InfantRisk Center ²⁵	Expert opinion
	It may be safe to defer or interrupt tamoxifen therapy to complete breastfeeding	Cardoso et al. ²⁸ POSITIVE trial (NCT02308085) https://clinicaltrials.gov	Expert consensus guidelines Randomized clinical trial (in recruitment phase)
Radiation therapy (RT)	Breastfeeding during RT may increase the risk of skin toxicity	Shachar et al. ⁶⁴	Expert opinion
	Irradiated breasts may produce milk with altered biochemical composition	Green ²² Guix et al. ²³	Case report Case report
Surgery	A full milk supply can be achieved and maintained by a single breast	Michaels and Wanner ¹⁵	Observation
	Lactating women undergoing breast surgery appear to have similar risks of wound complications as non-lactating women	Dominici et al. ⁵²	Retrospective cohort study
	An interruption in breastfeeding of up to 24 h may be advisable after dual-tracer sentinel lymph node biopsy	The InfantRisk Center ²⁵ Giammarile et al. ⁵⁷	Expert opinion Expert consensus guidelines
	Patients may benefit from perioperative lactation support programs	Rieth et al. ⁶²	Retrospective descriptive study

History of Mastectomy

Due to removal of the breast parenchyma, lactation would not be expected on the affected breast after a simple, skin-sparing, or nipple-sparing mastectomy. Women who have undergone mastectomy should be counseled that unilateral breastfeeding can produce milk sufficient for not only a singleton infant, but also for twins.¹⁵ Patients may benefit from antenatal hand expression as well as post-feed milk expression (hand expression and/or pumping) to upregulate milk production in the early postpartum period.¹⁶ To prevent nipple trauma that could impact lactation on a single breast, optimal infant latch should be achieved.

History of Breast Conservation Therapy (BCT): Lumpectomy and Radiation Therapy

A systematic review concluded that patients who have undergone breast conservation therapy (BCT) may later produce milk, but volume is significantly reduced in the majority of cases.¹⁷ Both surgery and radiation can impact lactational ability (Fig. 1).

Surgery involving the subareolar region may sever terminal ducts and obstruct outflow of breastmilk. Additionally, periareolar incisions may impact nipple innervation and potentially affect the milk ejection reflex and regulation of milk production.¹⁸ Rodent models have

demonstrated recanalization of ducts, and anecdotal evidence supports both recanalization and reinnervation after nononcologic breast surgery; however, the effects of radiation likely prevent these phenomena after BCT.¹⁹

Histopathologically, irradiated breasts exhibit epithelial atypia in the terminal ductal-lobular units, atypical stromal fibroblasts, fibrosis with or without atrophy, and non-specific vascular changes; these changes appear to be irreversible.^{20,21} Decreased nipple-areolar complex (NAC) elasticity and radiation-induced changes in milk composition, including increased sodium levels, may result in a strong infantile preference for the unaffected breast.^{17,22,23}

Chemotherapy

Chemotherapy may cause irreversible histopathologic changes that impact breastmilk production.²¹ An observational cohort study reported that among women treated for cancer during pregnancy, those who received chemotherapy reported a significantly lower rate of breastfeeding success (34% vs. 91%), particularly if they underwent more cycles (5.5 vs. 3.8).²⁴ Women who initiated chemotherapy earlier in gestation reported significantly more difficulties, potentially suggesting a negative effect on lactogenesis I in this population.

Endocrine Therapy

After the completion of other therapies, breast cancer patients with hormone receptor-positive tumors will be prescribed endocrine therapy. Aromatase inhibitors (AIs) are contraindicated in lactation, because they readily transfer into breastmilk and can suppress estrogen formation in the infant.²⁵ There are no data on the transfer of tamoxifen into breastmilk. Tamoxifen is known to inhibit

lactogenesis II, but its effects on established milk production are unknown.^{26,27} The European Society of Breast Cancer Specialists advises that tamoxifen therapy may be interrupted for pregnancy and/or breastfeeding.²⁸ Results of the Pregnancy Outcome and Safety of Interrupting Therapy for women with endocrine responsive breast cancer (POSITIVE) trial will provide much-needed data on this topic.²⁹ This study seeks to enroll 500 women from age 18–42 years who have completed 18–30 months of endocrine therapy; it will allow for an interruption in therapy of up to 2 years for pregnancy and/or breastfeeding. Preliminary results for the primary outcome of breast cancer free interval are anticipated in June 2020.

MANAGING LACTATION IN BREASTFEEDING WOMEN WITH A NEW BREAST CANCER DIAGNOSIS

Lactating women diagnosed with breast cancer will require support whether they continue to breastfeed during treatment or actively wean. Therefore, the multidisciplinary treatment team should include a lactation expert, such as an IBCLC and/or a breastfeeding medicine physician. In many cases, the patient must wean earlier than she and her child(ren) desire. Because undesired weaning can significantly impact the mother's mental health, psychosocial support is essential.³⁰ To minimize the risks of plugged ducts and mastitis, women should taper the frequency of breastfeeding and/or milk expression. They may require herbal and/or pharmacologic interventions to promote weaning, such as sage, peppermint oil, pseudoephedrine, or cabergoline.³¹

Radiologic Evaluation

Radiologic studies and interventions necessary at time of diagnosis are not contraindicated with breastfeeding. Milk fistula resulting from core-needle biopsy is rare and described on a case-report level.^{32,33} The American College of Radiology recommends ultrasonography as the first-line diagnostic imaging modality in breastfeeding women with a palpable mass, and digital breast tomosynthesis is the preferred adjunct.³⁴ Mammography (Fig. 2) and breast magnetic resonance imaging (MRI) with intravenous gadolinium contrast (Fig. 3) are safe in lactation.^{35,36} The sensitivity of mammography is decreased due to increased parenchymal density of lactating breasts, which can be partially ameliorated by breastfeeding or pumping immediately before the exam.³⁷ On MRI, lactating breasts demonstrate increased background parenchymal enhancement due to physiologic hypervascularity and diffusely increased T2 signal from

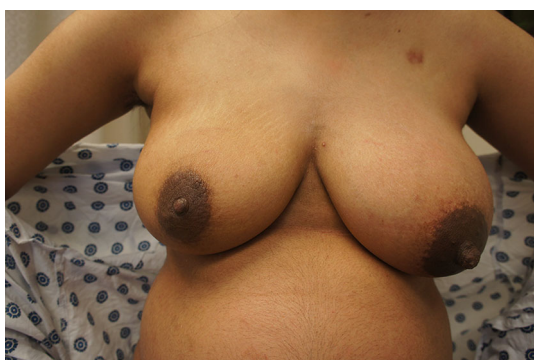

FIG. 1 Decreased lactational ability following breast conservation therapy. A 28-year-old patient status postneoadjuvant chemotherapy and breast conservation therapy for right breast triple-negative cancer diagnosed 2 years prior. At 28 weeks of pregnancy, reduced breast growth was noted on the affected side, consistent with decreased lactational ability

milk.³⁸ Despite these limitations, multiple reports document the diagnostic accuracy of MRI in the setting of lactation.^{39,40}

Nuclear medicine staging studies, such as bone scintigraphy and positron emission tomography (PET), utilize radioisotopes that are not excreted in breastmilk. However, radioactivity of organs may require brief separation of the mother and child; providers should consult their local nuclear medicine department as well as refer to International Commission on Radiological Protection (ICRP) guidelines related to specific studies and isotopes.^{41,42} It should be noted that due to the hypermetabolic nature of the lactating breast, additional areas of enhancement demonstrated on PET may require further workup and biopsy (Fig. 4). Computed tomography with intravenous iodinated contrast is safe in lactation and does not require interruption of breastfeeding.⁴³

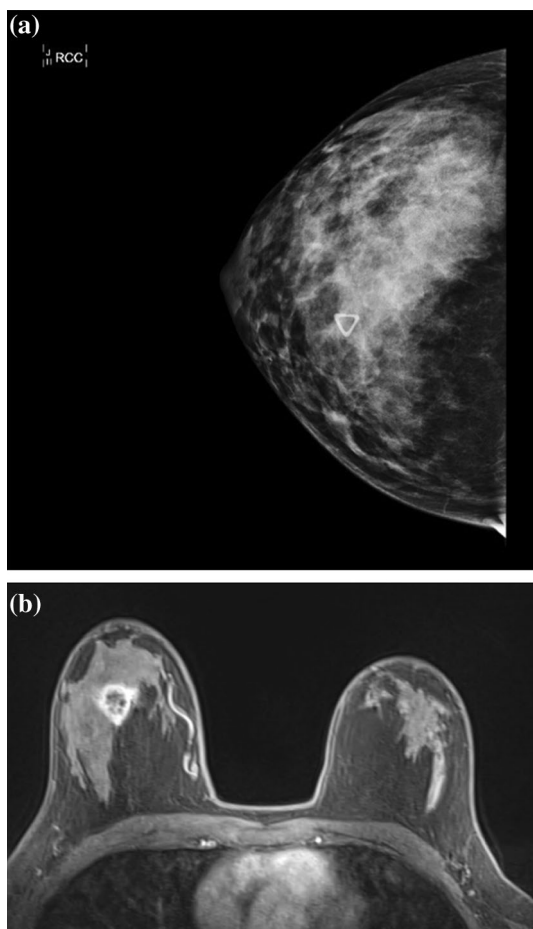

FIG. 2 **a** Extremely dense lactating breast tissue may obscure mammographic detection of a mass. Right mammogram of a 38-year-old patient with right breast cancer and deleterious BRCA mutation diagnosed at 7 months postpartum. **b** Supplemental imaging modalities may facilitate identification of postpartum breast cancers. Breast magnetic resonance imaging of the same patient demonstrating the right breast mass

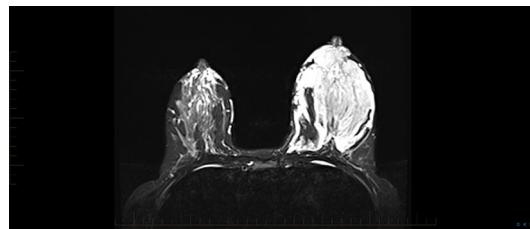

FIG. 3 Lactating breasts have high background enhancement on breast magnetic resonance imaging. Breast MRI obtained for extent of disease in a patient with new diagnosis of left breast cancer in an actively lactating breast. The patient had weaned on her right breast due to recurrent mastitis, demonstrating the difference in background enhancement of a lactating versus nonlactating breast

Chemotherapy

Because postpartum breast cancers demonstrate increased virulence and propensity for metastatic spread and may present at a locally advanced stage, many cases will benefit from neoadjuvant chemotherapy.³

Breastfeeding while receiving cytotoxic chemotherapy for breast cancer is contraindicated. A 2013 review details the level of evidence for each of the major classes of chemotherapeutic agents and describes a long half-life and a high rate of transfer from plasma to breastmilk of several agents commonly administered to breast cancer patients, including doxorubicin and cisplatin.⁴⁴ Carboplatin and paclitaxel readily pass into breastmilk and are associated with significant relative infant doses of these medications.⁴⁵ Infantile neutropenia was demonstrated several days after breastfeeding with maternal receipt of cyclophosphamide.^{46,47} No human data exist on anti-HER2 targeted agents during lactation. Despite the likelihood that a monoclonal antibody will have minimal excretion into breastmilk, trastuzumab and pertuzumab are nearly always administered in combination with other agents that are

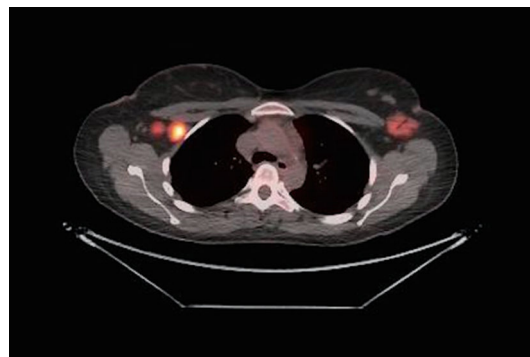

FIG. 4 Hypermetabolic activity from lactating breasts on positron emission tomography (PET) may prompt additional evaluation. PET CT performed on a lactating patient with a right breast cancer with hypermetabolic activity in the left axillary tail, with biopsy showing lactational change and resolution on follow-up surveillance imaging

considered unsafe in lactation.²⁵ As breast oncologic care continues to evolve and new agents are introduced, physicians may refer to the National Institute of Health's LactMed® database, a continually updated online resource addressing the safety of pharmaceuticals in lactation.⁴⁸

Patients who indicate interest in maintaining milk production during chemotherapy via expressing and discarding milk should be counseled about the risks of mastitis and other complications in the setting of neutropenia and also be advised that chemotherapy likely impairs lactation, as discussed above. It may be possible for some women to breastfeed safely between chemotherapy cycles; a waiting period of five serum half-lives of the agent or metabolite with the longest half-life is advised.⁴⁹ However, this practice may result in alterations of both the microbiome and metabolome of breast milk.⁵⁰

Surgery

General Considerations Theoretical risks exist regarding increased wound complications in the lactating breast, including bleeding related to hypervascular parenchyma, wound infections due to the presence of microbes in breastmilk, and milk fistulae. No data support additional antibiotic prophylaxis above current practice; in fact, the antimicrobial components of breastmilk may confer natural protection against wound infections.⁵¹ A cohort study of patients diagnosed with breast cancer during pregnancy showed an overall wound complication rate of 9%, consistent with rates observed in the general population of breast cancer surgery patients.⁵² None of the patients developed a milk fistula. Antepartum versus postpartum surgical treatment and total versus partial mastectomy had no impact on complication rates.

No consensus exists regarding optimal timing of surgery following weaning. While post-lactational involution has been well-studied in murine models, it is unknown whether the same events occur similarly in humans. Although many women report minimal milk production and high levels of epithelial apoptosis are observed 6 weeks after weaning, limited evidence suggests that human mammary involution is not complete until 12–18 months after the cessation of lactation.⁵³ Overall, the weaning process should not delay oncologic surgery.

Breast Surgery Some women diagnosed with breast cancer during lactation will require a mastectomy. Women who present with early-stage disease and some who demonstrate excellent clinical response to neoadjuvant chemotherapy may be candidates for breast conservation therapy (BCT). Regardless of surgical approach, unilateral breastfeeding from the unaffected breast will not interfere with breast cancer treatment. Women should be counseled

to increase the frequency and duration of breastfeeding on the unaffected breast while gradually decreasing the frequency and completeness of emptying the affected breast. If the patient desires uninterrupted breastfeeding or milk expression on the affected breast, we recommend avoiding a periareolar incision and ensuring the incision will not contact breast pump flanges.

Axillary Staging There are no data on the transfer of vital dyes such as methylene blue or isosulfan blue into breastmilk, nor on their oral bioavailability. Some sources advise a 24-h interruption in breastfeeding after intravenous administration of methylene blue, but no recommendations for intradermal administration exist.²⁵ Although specific doses of intravenous methylene blue can be safely administered to infants to treat acquired methemoglobinemia, several case reports document life-threatening neonatal toxicity from enteral administration.^{54–56} While no data on the lactational safety of intradermal injection of radiotracers for sentinel lymph node biopsy exist, some societies suggest a 24-h interruption in breastfeeding.⁵⁷ A 0–12 h interruption is recommended after *intravenous* administration of technetium-99-labeled radiotracers, supporting that a 24-h interruption after intradermal injection fits well within the recommended safety range for this clinical scenario.⁴²

Contralateral Surgery The National Comprehensive Cancer Network (NCCN) recommends contralateral prophylactic mastectomy (CPM) versus high risk imaging surveillance for some high-risk patients, including those with deleterious BRCA mutations.⁵⁸ Therefore, an aggressive surveillance regimen may be utilized and risk-reduction surgery delayed until after child bearing is complete. Patients without an oncologic indication for risk-reduction surgery who express interest in a CPM should be counseled that while CPM decreases the incidence of breast cancer, a Cochrane review concluded that insufficient evidence exists to determine whether this translates to a survival benefit.⁵⁹ In addition, CPM has been well documented to increase the risk of surgical complications.^{60,61} Furthermore, the relative reduction in breast cancer risk conferred by prophylactic mastectomy versus breastfeeding and chemoprevention remains unknown.

Perioperative Considerations Women undergoing breast cancer surgery will derive significant benefit from a comprehensive perioperative lactation support program.⁶² The Academy of Breastfeeding Medicine outlines recommendations for individualized perioperative lactation plans.⁶³ Appropriate medication selection, judicious fluid management, and allowing for direct

breastfeeding or milk expression in the recovery room can minimize the risk of mastitis and unnecessary interruptions in lactation.

Adjuvant Therapy: Radiation and Endocrine Therapy

Women electing to continue lactation and who require adjuvant radiation therapy likely will be breastfeeding solely from the unaffected breast at the time of radiotherapy. As external beam radiation fields are restricted to the affected breast and/or ipsilateral regional lymph node basins, no impact on the contralateral lactating breast is expected. Patients who desire to breastfeed from the affected breast during radiation therapy should be advised that radiation-induced histopathologic changes described above may increase the risk of complications, such as mastitis, which may interrupt and delay completion of therapy.^{20,21} One consensus panel advises against breastfeeding during radiation treatment due to concerns about increased risk of skin toxicity.⁶⁴ Additionally, skin and NAC changes may make infant latch and milk expression difficult, potentially predisposing the mother to skin breakdown and infection. While a postpartum breast cancer patient likely would not qualify for partial breast radiation, we recommend careful multidisciplinary management if this approach is considered and continued breastfeeding is desired.

If a woman has continued lactation throughout breast cancer treatment and meets criteria for adjuvant endocrine therapy, a nuanced discussion with the patient is indicated, with consideration given to issues discussed above.

CONCLUSIONS

Lactating women diagnosed with breast cancer and breast cancer survivors who wish to breastfeed constitute a vulnerable population that requires unique clinical support from oncologic multidisciplinary teams as well as lactation experts. While the body of literature on the intersection of breastfeeding and breast cancer has grown in recent years, much remains to be determined. In addition to the areas that warrant additional study described above, a particularly intriguing topic is the suitability of breastmilk as a biospecimen. Because epithelial cells, including those from the terminal lobular-ductal unit, are shed into breastmilk, analysis of breastmilk may facilitate an improved understanding of carcinogenesis.⁶⁵ As suggested by Murphy and colleagues, a breastmilk repository would enable more robust research that may translate into meaningful clinical impacts.

ACKNOWLEDGMENT Dr. Mitchell acknowledges her patients for consenting to share their clinical and radiographic images.

DISCLOSURE Helen M. Johnson and Katrina B. Mitchell have nothing to disclose.

REFERENCES

1. Stuebe A. The risks of not breastfeeding for mothers and infants. *Rev Obstet Gynecol.* 2009;2(4):222–31.
2. Collaborative Group on Hormonal Factors in Breast Cancer. Breast cancer and breastfeeding: collaborative reanalysis of individual data from 47 epidemiological studies in 30 countries, including 50302 women with breast cancer and 96973 women without the disease. *Lancet.* 2002;360(9328):187–95.
3. Callihan EB, Gao D, Jindal S, et al. Postpartum diagnosis demonstrates a high risk for metastasis and merits an expanded definition of pregnancy-associated breast cancer. *Breast Cancer Res Treat.* 2013;138(2):549–59.
4. Faupel-Badger JM, Arcaro KF, Balkam JJ, et al. Postpartum remodeling, lactation, and breast cancer risk: summary of a National Cancer Institute-sponsored workshop. *J Natl Cancer Inst.* 2013;105(3):166–74.
5. Office of the Surgeon General (US); Centers for Disease Control and Prevention (US); Office on Women's Health (US). The Surgeon General's Call to Action to Support Breastfeeding. Rockville (MD): Office of the Surgeon General (US); 2011. Rates of Breastfeeding. <https://www.ncbi.nlm.nih.gov/books/NBK52681/>. Accessed 4 Jan 2019.
6. The Lancet. Breastfeeding: a missed opportunity for global health. *Lancet.* 2017;390(10094):532.
7. Henry M, Huang LN, Sproule BJ, Cardonick EH. The psychological impact of a cancer diagnosed during pregnancy: determinants of long-term distress. *Psychooncology.* 2012;21(4):444–50.
8. International Board of Lactation Consultant Examiners: History. <https://ibclce.org/about-ibclce/history/>. Accessed 11 June 2019.
9. Academy of Breastfeeding Medicine: about ABM. <https://www.bfmed.org/about>. Accessed 11 June 2019.
10. BFAR. Breastfeeding after breast and nipple surgeries. www.bfar.org. Accessed 13 Nov 2018.
11. Gorman JR, Usita PM, Madlensky L, Pierce JP. A qualitative investigation of breast cancer survivors' experiences with breastfeeding. *J Cancer Surviv.* 2009;3(3):181–91.
12. Azim HA, Bellettini G, Gelber S, Peccatori FA. Breast-feeding after breast cancer: if you wish, madam. *Breast Cancer Res Treat.* 2009;114(1):7–12.
13. Connell S, Patterson C, Newman B. A qualitative analysis of reproductive issues raised by young Australian women with breast cancer. *Health Care Women Int.* 2006;27(1):94–110.
14. Helewa M, Lévesque P, Provencher D, et al. Breast cancer, pregnancy, and breastfeeding. *J Obstet Gynaecol Can.* 2002;24(2):164–80; quiz 181–4.
15. Michaels AM, Wanner H. Breastfeeding twins after mastectomy. *J Hum Lact.* 2013;29(1):20–2.
16. Chapman T, Pincombe J, Harris M. Antenatal breast expression: a critical review of the literature. *Midwifery.* 2013;29(3):203–10.
17. Leal SC, Stuart SR, Carvalho HA. Breast irradiation and lactation: a review. *Expert Rev Anticancer Ther.* 2013;13(2):159–64.
18. Schlenz I, Kuzbari R, Gruber H, Holle J. The sensitivity of the nipple-areola complex: an anatomic study. *Plast Reconstr Surg.* 2000;105(3):905–9.
19. Karacalar A, Orak I, Aydın O, Yalın T. Spontaneous recanalization of the divided lactiferous duct in the rat. *Ann Plast Surg.* 2005;54(2):196–200.
20. Schnitt SJ, Connolly JL, Harris JR, Cohen RB. Radiation-induced changes in the breast. *Hum Pathol.* 1984;15(6):545–50.

21. Moore GH, Schiller JE, Moore GK. Radiation-induced histopathologic changes of the breast: the effects of time. *Am J Surg Pathol.* 2004;28(1):47–53.
22. Green JP. Post-irradiation lactation. *Int J Radiat Oncol Biol Phys.* 1989;17(1):244.
23. Guix B, Tello JI, Finestres F, Palma C, Martínez A. Lactation after conservative treatment for breast cancer. *Int J Radiat Oncol Biol Phys.* 2000;46(2):515–6.
24. Stopenski S, Aslam A, Zhang X, Cardonick E. After chemotherapy treatment for maternal cancer during pregnancy: is breastfeeding possible? *Breastfeed Med.* 2017;12:91–7.
25. The InfantRisk Center. Texas Tech University Health Sciences Center. 2019. <https://www.infantrisk.com/>. Accessed 4 Jan 2019.
26. Shaaban MM. Suppression of lactation by an antiestrogen, tamoxifen. *Eur J Obstet Gynecol Reprod Biol.* 1975;4(5):167–9.
27. Masala A, Delitala G, Lo Dico G, Stoppelli I, Alagna S, Devilla L. Inhibition of lactation and inhibition of prolactin release after mechanical breast stimulation in puerperal women given tamoxifen or placebo. *Br J Obstet Gynaecol.* 1978;85(2):134–7.
28. Cardoso F, Loibl S, Pagani O, et al. The European Society of Breast Cancer Specialists recommendations for the management of young women with breast cancer. *Eur J Cancer.* 2012;48(18):3355–77.
29. Pagani O, Ruggeri M, Manunta S, et al. Pregnancy after breast cancer: are young patients willing to participate in clinical studies? *Breast.* 2015;24(3):201–7.
30. Stuebe AM, Horton BJ, Chetwynd E, Watkins S, Grewen K, Meltzer-Brody S. Prevalence and risk factors for early, undesired weaning attributed to lactation dysfunction. *J Womens Health (Larchmt).* 2014;23(5):404–12.
31. Eglash A. Treatment of maternal hypergalactia. *Breastfeed Med.* 2014;9(9):423–5.
32. Schackmuth EM, Harlow CL, Norton LW. Milk fistula: a complication after core breast biopsy. *AJR Am J Roentgenol.* 1993;161(5):961–2.
33. Barker P. Milk fistula: an unusual complication of breast biopsy. *J R Coll Surg Edinb.* 1988;33(2):106.
34. diFlorio-Alexander RM, Slanetz PJ, Moy L, et al. ACR appropriateness criteria. *J Am Coll Radiol.* 2018;15(11S):S263–75.
35. Hendrick RE. Radiation doses and cancer risks from breast imaging studies. *Radiology.* 2010;257(1):246–53.
36. Vashi R, Hooley R, Butler R, Geisel J, Philpotts L. Breast imaging of the pregnant and lactating patient: imaging modalities and pregnancy-associated breast cancer. *AJR Am J Roentgenol.* 2013;200(2):321–8.
37. Sabate JM, Clotet M, Torrubia S, et al. Radiologic evaluation of breast disorders related to pregnancy and lactation. *Radiographics.* 2007;27 Suppl 1:S101–24.
38. Vashi R, Hooley R, Butler R, Geisel J, Philpotts L. Breast imaging of the pregnant and lactating patient: physiologic changes and common benign entities. *AJR Am J Roentgenol.* 2013;200(2):329–36.
39. Espinosa LA, Daniel BL, Vidarsson L, Zakhour M, Ikeda DM, Herfkens RJ. The lactating breast: contrast-enhanced MR imaging of normal tissue and cancer. *Radiology.* 2005;237(2):429–36.
40. Oh SW, Lim HS, Moon SM, et al. MR imaging characteristics of breast cancer diagnosed during lactation. *Br J Radiol.* 2017;90(1078):20170203.
41. Leide-Svegborn S, Ahlgren L, Johansson L, Mattsson S. Excretion of radionuclides in human breast milk after nuclear medicine examinations. Biokinetic and dosimetric data and recommendations on breastfeeding interruption. *Eur J Nucl Med Mol Imaging.* 2016;43(5):808–21.
42. Mattsson S, Johansson L, Leide-Svegborn S, et al. Radiation dose to patients from radiopharmaceuticals: a compendium of current information related to frequently used substances. Annex D. Recommendations on breast-feeding interruptions. *Ann ICRP.* 2015;44(2 Suppl):319–21.
43. ACR Committee on Drugs and Contrast Media. American College of Radiology Manual on Contrast Media, Version 10.3. 11th edn. p 99–100. https://www.acr.org/-/media/ACR/Files/Clinical-Resources/Contrast_Media.pdf. Accessed 4 Jan 2019.
44. Pistilli B, Bellettini G, Giovannetti E, et al. Chemotherapy, targeted agents, antiemetics and growth-factors in human milk: how should we counsel cancer patients about breastfeeding? *Cancer Treat Rev.* 2013;39(3):207–11.
45. Griffin SJ, Milla M, Baker TE, Liu T, Wang H, Hale TW. Transfer of carboplatin and paclitaxel into breast milk. *J Hum Lact.* 2012;28(4):457–9.
46. Amato D, Niblett JS. Neutropenia from cyclophosphamide in breast milk. *Med J Aust.* 1977;1(11):383–4.
47. Durodola JI. Administration of cyclophosphamide during late pregnancy and early lactation: a case report. *J Natl Med Assoc.* 1979;71(2):165–6.
48. Drugs and Lactation Database (LactMed). U.S. National Library of Medicine, National Institute of Health, Health & Human Services. <https://toxnet.nlm.nih.gov/newtoxnet/lactmed.htm>. Accessed 4 Jan 2019.
49. Anderson PO. Cancer Chemotherapy. *Breastfeed Med.* 2016;11:164–5.
50. Urbaniak C, McMillan A, Angelini M, et al. Effect of chemotherapy on the microbiota and metabolome of human milk, a case report. *Microbiome.* 2014;2:24.
51. Hill DR, Newburg DS. Clinical applications of bioactive milk components. *Nutr Rev.* 2015;73(7):463–76.
52. Dominici LS, Kuerer HM, Babiera G, et al. Wound complications from surgery in pregnancy-associated breast cancer (PABC). *Breast Dis.* 2010;31(1):1–5.
53. Jindal S, Gao D, Bell P, et al. Postpartum breast involution reveals regression of secretory lobules mediated by tissue remodeling. *Breast Cancer Res.* 2014;16(2):R31.
54. Allegaert K, Miserez M, Lerut T, Naulaers G, Vanhole C, Devlieger H. Methemoglobinemia and hemolysis after enteral administration of methylene blue in a preterm infant: relevance for pediatric surgeons. *J Pediatr Surg.* 2004;39(1):E35–7.
55. Sills MR, Zinkham WH. Methylene blue-induced Heinz body hemolytic anemia. *Arch Pediatr Adolesc Med.* 1994;148(3):306–10.
56. Albert M, Lessin MS, Gilchrist BF. Methylene blue: dangerous dye for neonates. *J Pediatr Surg.* 2003;38(8):1244–5.
57. Giammarile F, Alazraki N, Aarsvold JN, et al. The EANM and SNMMI practice guideline for lymphoscintigraphy and sentinel node localization in breast cancer. *Eur J Nucl Med Mol Imaging.* 2013;40(12):1932–47.
58. National Comprehensive Cancer Network. NCCN Clinical Practice Guidelines in Oncology: genetic/familial high-risk assessment: breast and ovarian, Version 2.2019. https://www.nccn.org/professionals/physician_gls/pdf/genetics_screening.pdf. Accessed 19 Nov 2018.
59. Carbine NE, Lostumbo L, Wallace J, Ko H. Risk-reducing mastectomy for the prevention of primary breast cancer. *Cochrane Database Syst Rev.* 2018;4:CD002748.
60. Eck DL, Perdakis G, Rawal B, Bagaria S, McLaughlin SA. Incremental risk associated with contralateral prophylactic mastectomy and the effect on adjuvant therapy. *Ann Surg Oncol.* 2014;21(10):3297–303.
61. Silva AK, Lapin B, Yao KA, Song DH, Sisco M. The effect of contralateral prophylactic mastectomy on perioperative complications in women undergoing immediate breast reconstruction: a NSQIP analysis. *Ann Surg Oncol.* 2015;22(11):3474–80.

62. Rieth EF, Barnett KM, Simon JA. Implementation and organization of a perioperative lactation program: a descriptive study. *Breastfeed Med.* 2018;13(2):97–105.
63. Reece-Stremtan S, Campos M, Kokajko L, Medicine AoB. ABM clinical protocol #15: analgesia and anesthesia for the breastfeeding mother, Revised 2017. *Breastfeed Med.* 2017;12(9):500–6.
64. Shachar SS, Gallagher K, McGuire K, et al. Multidisciplinary management of breast cancer during pregnancy. *Oncologist.* 2017;22(3):324–34.
65. Murphy J, Sherman ME, Browne EP, et al. Potential of breast-milk analysis to inform early events in breast carcinogenesis: rationale and considerations. *Breast Cancer Res Treat.* 2016;157(1):13–22.

Publisher's Note Springer Nature remains neutral with regard to jurisdictional claims in published maps and institutional affiliations.